A Case Study of Individualised Homoeopathic Treatment Of Genital Warts By DR POOJA SHRIVASTAVA

Abstract: Genital warts also known as Condylomata Acuminata, are extremely common nowadays. In the modern medicine, topical use, cryotherapy, laser therapy, surgical excision; are different way of treatment but individualised homoeopathic medicines help to minimize the Chemical and surgical interventions.

Keywords: Genital warts, homoeopathy, Natrum muriaticum.

Abbreviations: OD – once a day, AD – Alternating Day

Introduction:

Genital warts or Condylomata Acuminata -

Also called venereal warts, these are papillary lesios caused by Human Papilloma Virus (HPV) usually type Marital history – unmarried **6 and 11.** These warts spread diffusely over the whole of the vulval area. These are multiple, large cauliflowerlike growths. They can be small as 1-5 mm in diameter but can also Grow into large masses over anogenital area. Labia majora, perineum, perianal area, and - vaginal skin are all affected. The growths are mostly transmitted sexually and are seen in women of childbearing age.

Anatomic distribution of Anogenital HPV infection is:- Perspiration – moderate, sticky mainly on palms Cervix 70%, Vulva 25%, Vagina 10% and Anus 20%.

Usually they appears 1-8 months after exposer Warts are the most easily recognized sign of genital HPV infection. Diagnosis:

Colposcopic study of this lesion aided by acetic acid application is important in the diagnosis of lesions on the cervix and 1% toluidine blue staining for the vulval lesions.[1,2].

Case study:

A 23 years female reported in Govt. homoeopathic medical college and hospital Bhopal O.P.D. with complaints of genital warts since 4-5 months.

On examination there was multiple small warts at vaginal introitus and vulvar region.

These pendenculated warts was gradually increasing in size and number associated with itching & burning that aggravates in evening and night.

She used to wash them with lukewarm water. She has history of constipation & haemorrhoids.

Aggravation: eating spices causes burning in anus.

Personal history:

Education – higher secondary (She has left her studies to fulfil her family's economic need).

Occupation – private worker

Diet – irregular

Sexual history - absent

Addiction – No

Physical generals-

Thermal reaction - chilly patient.

Appetite – decrease, no desire to eat.

Desire – Nothing significant

Thirst - thirsty.

Tongue – Dry

Stool - hard.

Urine – clear.

Sleep – sleepless due to continuous thoughts run in her mind, prefers lying on sides.

Dream – nothing significant.

Obst & Gynaec. History-

Menarche- 13 Yrs.

MH-28 days cycle / regular

3-4 days

Normal bright red bleeding with small clots

No leucorrhoea

Mental generals -

She gets easily angery at trifles but never expressed her anger. After getting angry she weeps in alone, consolation aggravation, desire to live alone in closed room, she answered everything in very reserved form. She always thinks of past unpleasant events, sensitive to noise. She has taken family responsibility at early age due to poor economic condition.

Diagnosis – Genital warts.

Analysis and evaluation of the symptoms with miasmatic analysis³

S. No.	Symptoms	Analysis	Evaluation	Miasmatic analysis's
1.	Anger suppressed	mental general	+++	Sycosis
2.	Remember past disagreeable events	mental general	+++	Psora
3.	Desire for alone	mental general	+++	Psora
4.	Oversensitive to noise	mental general	++	Psora
5.	Responsibility taken seriously	mental general	++	sycosis
6.	Chilly	Physical general	+++	Psora
7.	Thirsty	Physical general	+++	Psora
8.	Condylomata	Particular	+++	Sycosis

Repertorial Analysis - repertorisation was done using Synthesis 2.0 application. [4]

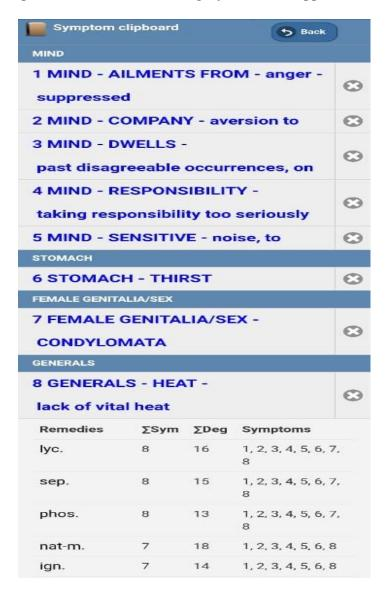

Prescription: After case taking and, repertorisation [4] and book references [5,7] Natrum Muriaticum 200/3doses come which cover seven rubrics after consulting materia for 3 days was prescribed, on date 19/12/2022.

Justification: In reportorial analysis, *Natrum muriaticum* medica [5,7] Natrum Muriaticum was found to be most appropriate for this case covering generals, physical and mental picture of patient.

Follow-up

Date	Symptoms	Justification of symptom	Prescription
30/12/2022	Relief in itching and burning & size of warts as it is.	Slight Improvement	Rubrum metallicum/BD/ for 15 days
18/01/2023	Size of warts reducing, sound sleep. Complaining of constipation.	Improvement continued	Natrum Muriaticum 200/ 2dose/AD Rubrum metallicum/BD/ for 15 days
05/02/2023	Sound sleep, appetite increase and warts decrease in size and number.	Improvement continued	Rubrum metallicum/BD/ for 30 days
16/03/2023	Only one Wart Remaining.	Improvement continued	Rubrum metallicum/BD/ for 30 days
19/05/2023	No warts now, area clean.	Improvement continued	Nat mur 200 single dose Rubrum met BDx 15 Days

Discussion

This was the case of multiple genital warts at vaginal introitus and vulval region as per on clinical examination, which occurred in a female aged 23 years with history of constipation and hemorrhoids.

In this case, Natrum muriaticum was selected as a similimum on the basis of totality of symptoms.

Conclusion

Homoeopathy is a Holistic system of medicine which treat the patient as a whole on the basis of totality of symptoms.

References

- Konar H; D C Dutta's Textbook of Gynecology 6thedition; New Delhi; JBM(P)2014; p.151
- Padubidry VG. Daftary SN, Shaws Textbook of Gynaecology 16th edition; Elsevier (P);156-158
- Choudhury HM, Indication of Miasm, 2nd edition; Jain (P)
- Synthesis application 2.0.
- Boericke W. Boericke's New Manual of Homoeopathic Materia Medica with Repertory – Third Revised & Augmented Edition Based on Ninth Edition, New Delhi B. Jain Publishers; 2015: 459-462.
- Sarkar BK, Organon of medicine. Delhi: Birla publications Pvt.Ltd;2005-2006.
- Kent JT, Lectures on Homoeopathic Philosophy, Low price edition, New Delhi; B. Jain publishers, 2016 757-788...